Fig. 1



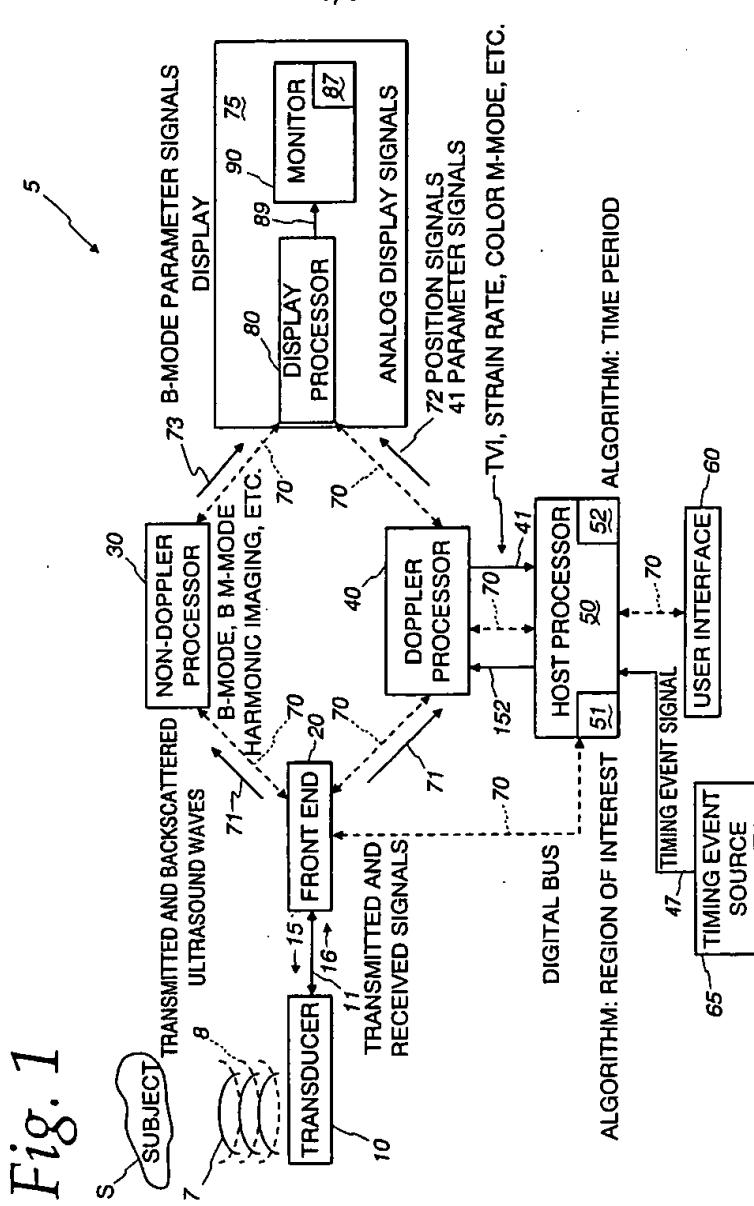

2/6

*Fig. 2*

MYOCARDIUM TISSUE  
STRUCTURE 105

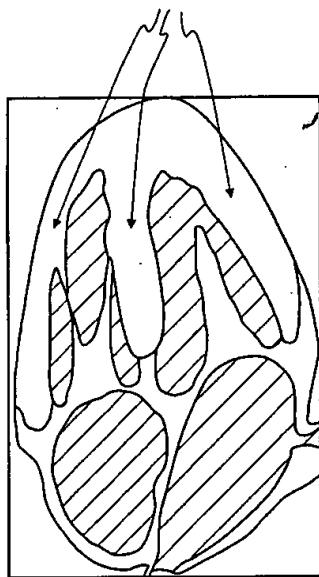

APICAL 4-CHAMBER  
VIEW OF HEART

+

Fig. 3

3/6



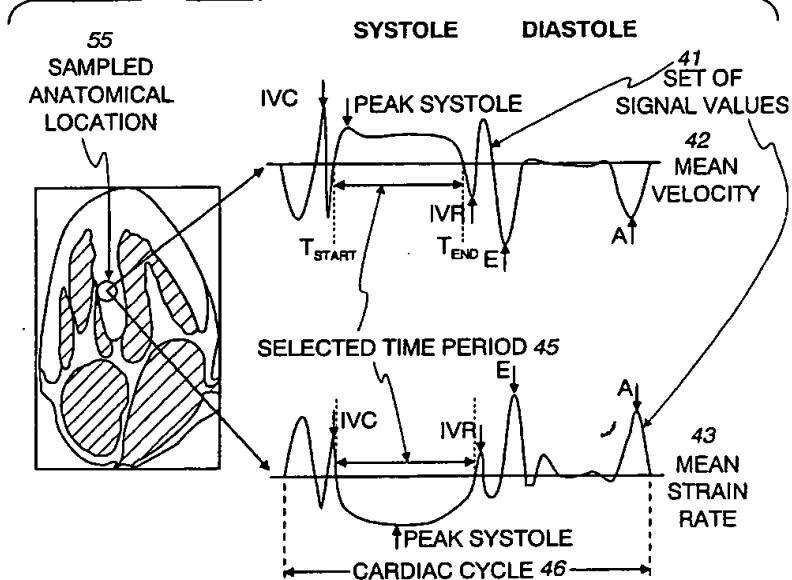

三〇〇四

*Fig. 4*



Fig. 5

4/6





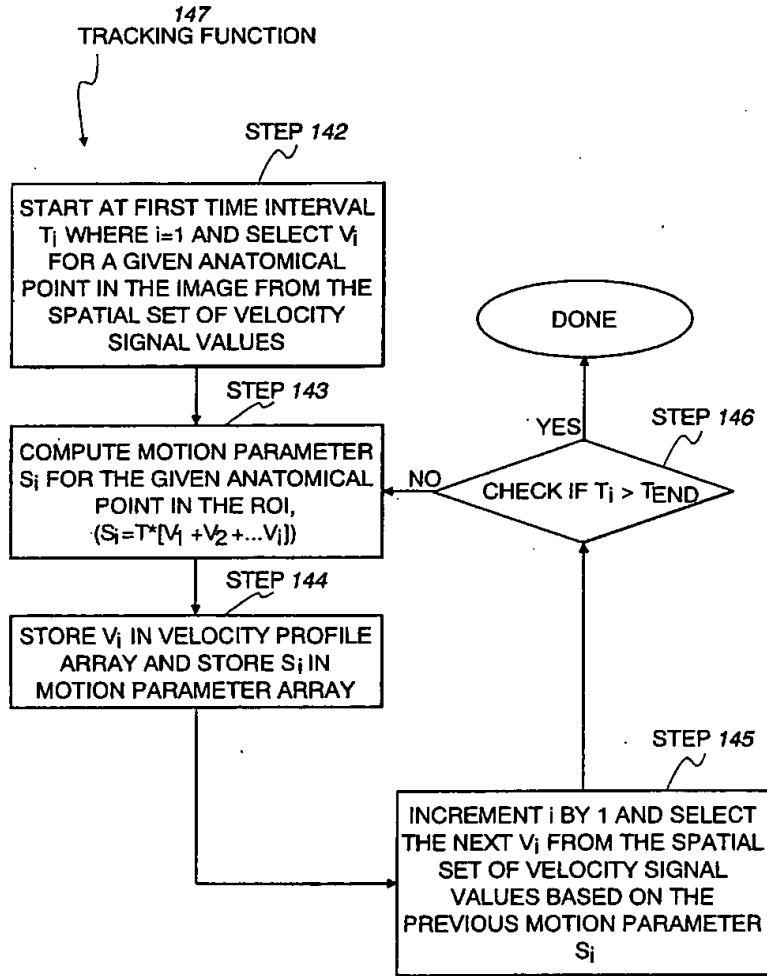

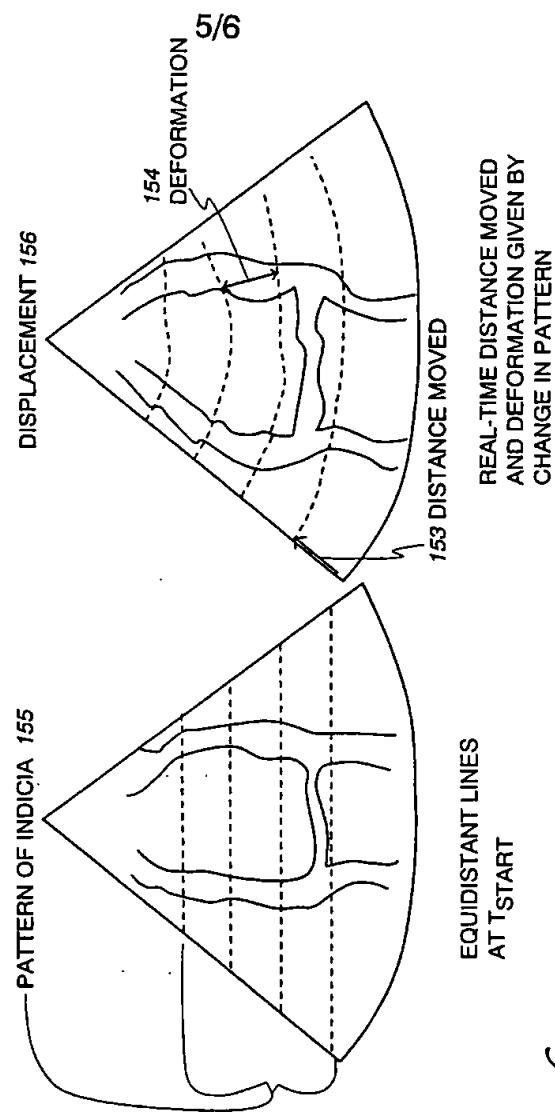

*Fig. 6*

Fig. 7

